Cerebral Venous-Sinus Thrombosis: A Case Series Analysis

Nahid Ashjazadeh¹, Afshin Borhani Haghighi², Maryam Poursadeghfard², Hoseinjan Azin³

Abstract

Background: Cerebral venous-sinus thrombosis is an uncommon form but important cause of stroke, especially in young-aged women.

Methods: We performed a retrospective descriptive-analytical study in which 124 patients with cerebral venous-sinus thrombosis, who referred to Nemazee Hospital, Shiraz University of Medical Sciences from January 2000 to March 2008, were included, and their demographic, etiologic, radiological and prognostic characteristics were evaluated.

Results: The patients' mean age was 34.01±10.25. Eighty seven (70.16%) were women and 37 (29.83%) were men. The most frequent clinical manifestations were headache, papilledema and seizures. Fifty seven (65.51%) women took oral contraceptive pills. Twenty of 57 women (35.08%) took the pill longer than one month to be able to fast in Ramadan or perform the Hajj ceremonies. In the mean time they developed cerebral venous-sinus thrombosis. Superior sagital sinus, with or without lateral sinuses, was the most involved area (70.96%). High mortality and morbidity rates (14.51% and 35.48%, respectively) were found in patients. Poor prognostic factors at the time of admission were stupor and coma (P=0.001) and evidence of hemorrhage in primary CT scan (P=0.005).

Conclusion: Taking oral contraceptive pills was a main factor associated with cerebral venous-sinus thrombosis. Clinical manifestations, prognostic factors, common involved sinuses and image findings of this study were similar to those of other studies. Health care policy makers should design a plan to warn susceptible women of the risk of cerebral venous-sinus thrombosis, and to educate them the ways to prevent it.

Iran J Med Sci 2011; 36(3): 178-182.

Keywords ● Intracranial sinus thrombosis ● oral contraceptives ● stroke

Correspondence

Rafsanjan, Iran.

Shiraz, Iran.

Shiraz, Iran.

Nahid Ashjazadeh MD, Department of Neurology, Nemazee Hospital, Nemazee Square, Zand street, Shiraz, Iran. Tel: +98 711 6121065 Fax: +98 711 6261089

¹Shiraz Neurosciences Research Center, Department of Neurology, Shiraz

University of Medical Sciences,

²Department of Neurology, Shiraz University of Medical Sciences,

³Department of Neurology, Rafsanjan University of Medical Sciences,

Emails: nahidashjazadeh@yahoo.com neuroscien@sums.ac.ir Received: 30 June 2010

Received: 30 June 2010 Revised: 27 April 2011 Accepted: 8 May 2011

Introduction

Cerebral venous-sinus thrombosis (CVST) is a potential lifethreatening condition that requires rapid diagnosis and urgent treatment. Its epidemiology has changed over past few decades. Its increasing prevalence may be attributed to not only increased ease of diagnosis by modern imaging tools such as magnetic resonance imaging (MRI), but also to the increment of underlying causes including use of oral contraceptive pills (OCPs).^{1,2} Cerebral venous-sinus thrombosis seems relatively more frequent in South Asia and Middle East.¹ This study aims to report demographic, etiologic, radiological and prognostic characteristics of patients with CVST in Fars province in the south of Iran.

Materials and Methods

The study is a retrospective analysis of medical records of 124 patients with CVST, who referred to Nemazee Hospital, a teaching hospital affiliated with Shiraz University of Medical Sciences, from January 2000 to March 2008. Written informed consents were obtained from all patients. Patients with related CVST manifestations underwent cerebral MRI and magnetic resonance venography (MRV). Contrast digital subtraction venography was conducted in some patients with equivocal diagnosis. Patients whose presentations could be explained better by any other neurological diseases or those whose imaging revealed congenital hypoplasia of dural sinuses were excluded. Brain and paranasal sinuses MRI, high resolution computer tomography (CT) scan of chest, abdominal and pelvic organs, bone scan, and tumor marker measurement were performed to evaluate infections and malignancies. In addition to routine laboratory evaluations, sickle cell and sucrose lysis tests were done. Also, plasma concentrations of proteins C and S, and antibodies such as anticardiolipin, antinuclear, anti-double-stranded DNA and antibeta2-glycoprotein were measured. Pathergy skin test and HLA-B51 antigen were evaluated in patients suspected to have Behcet's disease (BD). All patients with non-septic CVST, even those with hemorrhage, received intravenous

heparin followed by oral warfarin for a period of six months. Thrombosis profile was recorded in all patients, and when a substantial cause of thrombophilia was found, warfarin was prescribed as a life-long treatment. The patients' demographic characteristics, clinical manifestations, laboratory finding, neuro-imaging investigations, treatment options and prognosis were also studied.

Statistical Analysis

Findings were analyzed using Statistical Package for Social Sciences (SPSS software version 11.5). The data are reported as mean±SD for quantitative variables, and as count and percent for qualitative variables. Chisquare test was used to analyze qualitative findings. A P value of ≤0.05 was considered statistically significant.

Results

The mean age of the participants was 34.01±10.25. Eighty seven (70.16%) were women and 37 (29.83%) were men. Eleven (8.87%) had septic CVST and 113 (91.12%) had non-septic cerebral venous thrombosis (CVT). The most frequent clinical manifestations were headache in 116 (93.54%), papilledema in 48 (62.3%), seizures in 28 (36.4%), neurological deficit in 44 (35.48%), and decreased level of consciousness in 31 patients (25%).

Table 1 shows the most common findings in 124 patients with CVST. Twenty out of 57 women (35.08%) took OCPs to prevent menstruation to be able to perform Ramadan fasting and Hajj ceremony. Common thrombosed intracranial sinuses are presented in figure 1.

Etiology	Etiology subsets	Male	Female	Total
Hormone related		(n=0)	(n=67)	67 (54.03%)
	OCP	Ò	57	57 (45.95%)
	Pregnancy, postpartum	0	10	10 (8.06%)
Rheumatologic diseases		(n=7)	(n=6)	13 (10.48%)
	BD	5	2	7 (5.64%)
	APLS	2	2	4 (3.22%)
	SLE	0	2	2 (1.61%)
Infections cause		(n=7)	(n=4)	11 (8.87%)
	Mastoiditis	3	1	4 (3.22%)
	Otitis media	2	2	4 (3.22%)
	Sinusitis	2	1	3 (2.41%)
Thrombophilic state		(n=3)	(n=2)	5 (4.03%)
	Protein C deficiency	1	1	2 (1.61%)
	Protein S deficiency	1	1	2 (1.61%)
	Mixed hyperhomocysteinemia and	1	0	1 (0.80%)
	Protein C deficiency			
Others	Trauma, malignancy, liver disease,	11	1	12 (9.67%)
Undefined	- ,	9	7	16 (12.90%)
Total		37	87	124 (100%)

OCP: oral contraceptive pill, BD: Behcet's disease, APLS: antiphospholipid antibody syndrome, SLE: systemic lupus erythematosus

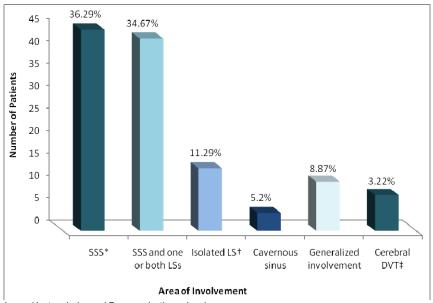

^{*}Superior sagital sinus, †Lateral sinus, ‡Deep vein thrombosis

Figure 1: Frequencies of thrombosis in various intracranial sinuses.

Eighteen (14.51%) patients passed away. Poor prognostic factors at the time of admission were stupor or coma (P=0.001) and parenchymal with or without subarachnoid hemorrhage in first CT scan (P=0.005). Recurrent thrombosis developed in 12 patients (9.67%) and consisted of recurrent CVST in one patient (0.80%), lower extremity deep vein thrombosis (DVT) in 10 patients (8.06%) and hepatic vein thrombosis in one patient (0.80%).

Discussion

A number of previous studies demonstrated increasing incidence of CVST in Iran.³⁻⁵ Such an increased profile prompted us to investigate the underlying causes of CVST in Iranian peoples. The present study is similar to some previous ones in terms of female predominance, clinical manifestations, and the involved sinus of CVST.³⁻¹⁰

The use of OCPs might be the main factor associated with CVST in our study. The combined OCPs increase the risk of CVST, and odds ratio increases to 30.0, 79.3 and 19.5 in the presence of V Leiden factor, prothrombin mutation or hyperhomocysteinemia, respectively.² Twenty women (35.08%) took OCP for a duration longer than one month to prevent menstruation during religious ceremonies such as Ramadan fasting or Hajj, and developed CVST during the period of the drug use. A similar finding has been reported in other parts of Iran, 11 but not in other countries. Dehydration during Ramadan fasting and immobilization

during long journey of Hajj pilgrims are other factors in these situations. Hyperhomocysteinemia is a known risk factor for venous thrombosis. It results from low socioeconomic conditions secondary to deficient nutritional status, low plasma folate and vitamin B_{12} levels, which are associated with an increased risk of CVST in some developing countries. 12,13

A small percentage (5.64%) of our patients had BD. The prevalence of BD is 16 in 100,000 people in Iran.¹⁴ The frequency of neurological manifestations in Behcet's disease ranges from 5% to 30%. 15 Borhani-Haghighi et al, 16 reported that 22% of patients with Neuro-Behcet's disease developed CVST. This might justify the high frequency of the disease as an underlying cause of CVST in Iran. Some patients of this study had primary antiphospholipid antibody syndrome (APLS) and systemic lupus erythematosus (SLE). The role of antiphospholipid antibodies and other lupus anticoagulants in the evolution of CVST has been previously reported. 17,18 Thrombophilia conditions including deficiency of proteins C and S appeared in 6.5% of the patients. One of our patients, who was also reported by Borhani-Haghighi et al. 19 had a rare sporadic combined hyperhomocysteinemia and protein C deficiency.

The mortality and morbidity rates in our patients were higher than some previous studies. The mortality rate was 14.51% in the present study, whereas that of patients with CVST in an international study on cerebral vein and dural sinus thrombosis (ISCVT) was 8.3%. Higher mortality in the present study might be

due to the referral nature of our center, which excluded patients with milder course as well as the lack of neuro-intensive care units. Presence of coma or stupor (P=0.001), parenchymal hemorrhage (P=0.005) at the time of admission, and cancer were common predictors of high mortality rate in this study and other previous studies. ^{3,6,8,20}

Increased morbidity in the present study (35.48%) compared to that of ISCVT (26.92%) may be attributed to retrospective nature of our study in a clinic-based follow-up. Headache, optic atrophy and focal neurological deficits were major sequels, which were similar to those reported in Azin et al.³ and Hameed et al.²¹

Extracranial venous thrombosis in our study was approximately two times more than what was reported in a study by Ferro et al.⁶ (8.06% vs 4.3%). Predisposing factors for recurrent thrombosis were malignancy, postpartum state, OCP, BD, SLE, and APLS. This study sheds new light on the subject, and suggests using important methods including organ mobilization and prophylactic anti-coagulative drugs in patients with cerebral venous-sinus thrombosis. It also emphasizes prompt diagnosis and treatment of thrombophilic conditions to prevent thrombosis formation more than before.

Conclusion

The findings of the study indicate that the use of OCPs was a main factor associated with CVST. Clinical manifestations, prognostic factors, involved sinuses and imaging findings of our study were similar to those of other studies. Mortality and morbidity rates were high in our patients (14.51 % and 35.48 %, respectively). Moreover, the findings may suggest that health care policy makers should design a plan to warn susceptible women of the risk of CVST and educate them the ways to prevent it.

Acknowledgment

We would like to thank Ms. Hosseini and Ms. Gholami from Shiraz Neurosciences Research Center for their kind assistance.

Conflict of Interest: None declared

References

- 1 Siddiqui FM, Kamal AK. Incidence and epidemiology of cerebral venous thrombosis. *J Pak Med Assoc* 2006; 56: 485-7.
- 2 Saadatnia M, Tajmirriahi M. Hormonal contraceptives as a risk factor for cerebral

- venous and sinus thrombosis. *Acta Neurol Scand* 2007; 115: 295-300.
- 3 Azin H, Ashjazadeh N. Cerebral venous sinus thrombosis-clinical features, predisposing and prognostic factors. *Acta Neurol Taiwan* 2008; 17: 82-7.
- 4 Saadatnia M, Mousavi SA, Haghighi S, Aminorroaya A. Cerebral vein and sinus thrombosis in Isfahan-Iran: a changing profile. *Can J Neurol Sci* 2004; 31: 474-7.
- 5 Rahimi Z, Mozafari H, Bigvand AH, et al. Cerebral venous and sinus thrombosis and thrombophilic mutations in Western Iran: association with factor V Leiden. *Clin Appl Thromb Hemost* 2010; 16: 430-4.
- 6 Ferro JM, Canhão P, Stam J, et al. Prognosis of cerebral vein and dural sinus thrombosis: results of the International Study on Cerebral Vein and Dural Sinus Thrombosis (ISCVT). Stroke 2004; 35: 664-70.
- 7 Stam J. Thrombosis of the cerebral veins and sinuses. *N Engl J Med* 2005; 352: 1791-8.
- Masuhr F, Mehraein S, Einhäupl K. Cerebral venous and sinus thrombosis. *J Neurol* 2004; 251: 11-23.
- 9 Ameri A, Bousser MG. Cerebral venous thrombosis. Neurol Clin 1992; 10: 87-111.
- 10 Daif A, Awada A, Al-Rajeh S, et al. Cerebral venous thrombosis in adults: A study of 40 cases from Saudi Arabia. *Stroke* 1995: 26: 1193-5.
- 11 Saadatnia M, Haghighi S, Ziaei J, et al. Oral contraceptive pills misuse and cerebral vein sinus thrombosis: a growing health problem in Isfahani women. *J Neurol* 2004; 251: 300.
- 12 Nagaraja D, Noone ML, Bharatkumar VP, et al. Homocysteine, folate and vitamin B(12) in puerperal cerebral venous thrombosis. *J Neurol Sci* 2008; 272: 43-7.
- 13 Cantu C, Alonso E, Jara A, et al. Hyprehomocysteinomia, Low folate and vitamin B12 concentration, and methylene tetrahydrofolate reductase mutation in cerebral venous thrombosis. *Stroke* 2004; 35: 1790-4.
- 14 Davatchi F, Shahram F, Akbarian M, et al. Behcet's Disease: Analysis of 3443 cases. *APLAR Journal of Rheumatology* 1997; 1: 2-5
- 15 Ashjazadeh N, Borhani Haghighi A, Samangooie Sh, Moosavi H. Neuro-Behcet's disease: a masquerader of multiple sclerosis. A prospective study of neurologic manifestations of Behcet's disease in 96 Iranian patients. Exp Mol Pathol 2003; 74: 17-22.
- 16 Borhani-Haghighi A, Samangooie S, Ashjazadeh N, et al. Neurological manifesta-

- tions of Behcet's disease. Saudi Med J 2006; 27: 1542-6.
- 17 Uthman I, Khalil I, Sawaya R, et al. Lupus anticoagulant, factor V Leiden, and methylenetetrahydrofolate reductase gene mutation in a lupus patient with cerebral venous thrombosis. *Clin Rheumatol* 2004; 23: 362-3.
- 18 Lee MK, Kim JH, Kang HR, et al. Systemic lupus erythematosus complicated with cerebral venous sinus thrombosis: a report of two cases. J Korean Med Sci 2001; 16: 351-4.
- 19 Borhani-Haghighi A, Sabaeiyan B, Nejabat

- M, Omrani G. Coexistence of Hyperhomocysteinemia and Protein C Deficiency in the Development of Sinus Thrombosis a Case Report. *Iranian Journal of Endocrinology and Metabolism* 2006; 8: 345-51.[In Persian]
- 20 Canhão P, Ferro JM, Lindgren AG, et al. Causes and predictors of death in cerebral venous thrombosis. *Stroke* 2005; 36: 1720-5.
- 21 Hameed B, Syed NA. Prognostic indicators in cerebral venous sinus thrombosis. *J Pak Med Assoc* 2006; 56: 551-4.