Sweet Syndrome Accompanying Inflammatory **Bowel Disease in a Child**

Anahita Sanaei Dashti¹, Esmaeel Sadeghi², Perikala Vijayananda Kumar³

¹Pediatric Infection Research Center (PIRC). Mofid Children Hospital, Shaheed Beheshti University of Medical Sciences. Tehran, Iran. ²Pediatric Infectious Diseases, Nemazee Hospital. ³Department of Pathologist,

Correspondence:

Shiraz, Iran.

Shaheed Faghihi Hospital,

Anahita Sanaei Dashti MD. Pediatric Infection Research Center (PIRC), Mofid Children Hospital, Shaheed Beheshti University of Medical Sciences, Tehran, Iran, Tel/Fax: +98 21 22924490

Shiraz University of Medical Sciences,

Email: anahita_sam@yahoo.com Received: 4 May 2009 Revised: 19 September 2009 Accepted: 15 November 2009

Abstract

Acute neutrophilic dermatosis, first described in 1964 by Robert Douglas Sweet, is characterized by sudden onset fever, neutrophilic leukocytosis, and well demarcated erythematous papules, nodules, and plaques with dense neutrophilic infiltrates on histologic evaluation.

Here is a report of a 7-year-old girl who presented with high grade fever, and discrete erythematous papular skin eruptions, which gradually increased in number and involved the face, trunk, extremities, palms, soles, hard palate, and palatal tonsils. The skin eruptions evolved to pustules and after coalescing caused large crusted plaques, with mild tenderness but without any pruritus. White blood cells were 36900/ml with 92% neutrophils. Skin biopsy test was compatible with acute febrile neutrophilic dermatosis, so prednisolone (1 mg/kg/day) was started that led to a rapid defervescence and significant improvement of dermatosis. After a few days, the patient presented with fever and arthritis of right elbow, both ankles, and wrists, so she was re-admitted. She also developed bloody diarrhea during the hospital stay. Colonoscopy and intestinal biopsy were performed, which confirmed the diagnosis of ulcerative colitis. Prednisolone, sulfasalazine, and naproxen were prescribed. The fever and diarrhea stopped after a few days and joint swelling decreased. She was discharged 2 weeks after the admission with a rather good general condition. Inflammatory bowel disease can be one of the several conditions accompanying sweet syndrome.

Iran J Med Sci 2010; 35(1): 61-64.

Keywords • Sweet syndrome • acute neutrophilic dermatosis inflammatory bowel disease

Introduction

cute neutrophilic dermatosis, first described in 1964 by Robert Douglas Sweet, 1 is characterized by sudden onset fever, neutrophilic leukocytosis, and well demarcated erythematous papules, nodules and plaques with dense neutrophilic infiltrates on histologic evaluation. The individual lesions are often pseudovesicular or pseudopustular but may be frankly pustular, bullous or ulcerative.1

The condition is more common in female patients and the mean age of its onset is the mid fifties to late fifties, although case reports in neonates as young as 10-day-old have been published.² Here we report a child with classic features of Sweet syndrome who had accompanying features of inflammatory bowel disease.

Case Presentation

The patient was a 7-year-old girl from south of Iran (Bandar-e-Lengeh city) who was admitted three times in the pediatric ward of Nemazee Hospital.

In the first admission, she presented with productive cough, fever, and respiratory distress starting from a few days before admission. She underwent bronchoscopy, which revealed the presence of thick secretions and inflammation in the trachea. Gram stain and culture of the secretions yielded no organism. She received clindamycin and discharged after a few days. Laboratory data were: erythrocyte sedimentation rate (ESR)=78mm/hour, Creactive protein (CRP)=192mg/L, white blood cells (WBC) count=18200/µL, neutrophils=74%, and lymphocytes=26%.

Twelve days after discharge, she was readmitted with high grade fever, and discrete erythematous papular skin eruptions, starting from 7 days before admission. Papular lesions gradually increased in number and involved the face, anterior aspect of trunk, upper and lower extremities, palms, soles, and also the hard palate and palatal tonsils. Most of papules rapidly evolved to pustules and after coalescing, caused large crusted plaques over the face and extremities, with mild tenderness but without any pruritus (figure 1).

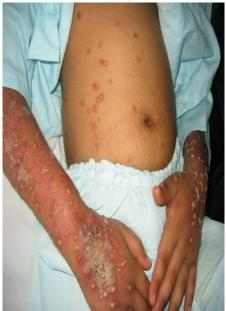

Figure 1: Skin lesions of the patient with Sweet syndrome.

Despite the high grade fever, she was not toxic and had no complaint regarding central system, joints, respiratory or nervous

cardiovascular system.

Laboratory data on re-admission were: WBC: 36900/µL (neutrophils 92%, lymphocytes 5%, monocytes 3%), ESR:117 \rightarrow 192mm/hour, and CRP:192 \rightarrow 48mg/L.

Serum immunoglobulins levels and nitroblue tetrazolium (NBT) test showed normal range values and HIV antibody was negative.

Chest radiography, abdominal sonography, echocardiography, and bone marrow examination were all normal.

Throat secretions and blood cultures were repeated three times with negative results. Gram staining and culture of the skin lesions were repeated for six times, which revealed no organism. Tzanck smears of the pustules were also negative.

Because of the high grade fever and widespread skin eruptions, we prescribed parenteral vancomycin, ceftazidime and topical mupirocin without any benefit. Eventually a skin biopsy was performed that showed ulceration, dermal edema, and perivascular neutrophilic infiltration. There was mild lymphocytic and histiocytic cell infiltration in the dermis. However there was no true vasculitis (figure 2). The histological diagnosis was compatible with acute febrile neutrophilic dermatosis. Prednisolone (1 mg/kg/day) was started that led to rapid defervescence and significant improvement of dermatosis in a few days, without any new eruption. She was discharged in a satisfactory condition.

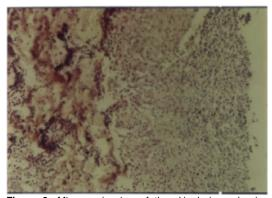

Figure 2: Microscopic view of the skin lesions showing perivascular infiltration of polymorphonuclear cells. (H& E staining×10).

Ten days after discharging from the second admission, she presented with fever and arthritis of right elbow, both ankles, and both wrists and was admitted again. She also developed bloody diarrhea during the hospital stay. Colonoscopy and intestinal biopsy were performed, which confirmed the diagnosis of ulcerative colitis.

Laboratory data on the third admission were: ESR=72 mm/hour, CRP=192mg/L, and WBC=18400/µL (neutrophil 75%, lymphocytes 17%, monocytes 8%). ANA, anti-dsDNA, antineutrophil cytoplasmic antibodies (ANCA), and anticardiolipin antibodies (ACLA) were all negative. Joint tap evaluation showed sterile fluid with normal profile. Joint sonography showed fluid in joints plus synovial thickening.

Prednisolone, sulfasalazine and naproxen were started orally in standard doses (1 mg/kg/day, 10mg/kg/day, and 50 mg/kg/day respectively). The fever and diarrhea stopped after a few days and joint swelling decreased. She was discharged 2 weeks after the admission with a rather good general condition. She has been also visited in a monthly period in the outpatient clinic. Her general condition was favorable after 12 months follow-up. In the last follow-up visit ESR was 26mm/hour and CRP was negative.

Table 1 depicts diseases that are reported to be associated with acute febrile neutrophilic dermatosis.

Discussion

The etiology of Sweet syndrome is unknown. It is presumed to be a type of hypersensitivity reaction which leads to stimulation of a cascade of cytokines that precipitate neutrophil activation and infiltration. T-cell mediated immune response has also been postulated.3

Many patients present with a febrile upper

respiratory tract infection, tonsillitis, or flulike syndrome, 1-3 weeks before the onset of skin lesions. The most common infection in such patients is upper respiratory tract infection.8 The present patient also had an episode of upper respiratory tract infection and tracheitis 3 weeks before the onset of skin lesions. Hazen and Cohen separately reported cases of Sweet syndrome after URI. 9,10

Sweet syndrome has been associated with a variety of conditions such as malignancies. rheumatologic disorders, glycogen storage disease, congenital dyserythropoiesis, Fanconi anemia, erythema multiform, drugs reactions, and inflammatory bowel disease. 11,12 Our patient developed inflammatory bowel disease a few weeks after skin lesions, and responded dramatically to sulfasalazine.

Sweet syndrome accompanied by inflammatory bowel disease has been reported in the literature.⁸ Azeka and co-workers reported ten patients with Sweet syndrome. Of them one patient had ulcerative colitis. 13

Two major and six minor criteria for diagnosis of sweet syndrome have been proposed. A definitive diagnosis requires the presence of both major and at least two minor criteria. The major criteria are abrupt onset of tender erythematous or violaceous plaques and predominantly neutrophilic infiltrates in the dermis without leukocytoclastic vasculitis. The minor criteria include fever, arthralgia, conjunctivitis, and underlying conditions such as malignancy. leukocytosis, and lack of response to antibiotic

Table 1: Various dise	eases that are	associated	with Swee	t syndrome

Malignancy	Hematologic malignancies:
	 myeloid chronic myelogenous leukemia, Myelodysplasia, acute myeloid leukemia (AML)
	• nonmyeloid hematologic malignancies: Hodgkin disease, cutaneous T-cell lymphoma, non-
	Hodgkin lymphoma, hairy cell leukemia, multiple myeloma
	Non-hematologic malignancies:
	genitourinary, breast, and gastrointestinal cancers, osteosarcoma, oral cancer/tonsil cancer,
	ovarian cancer, thyroid cancer, lung cancer, pheochromocytoma, and rectal carcinoma
Immunologic Diseases	Rheumatoid arthritis
	Systemic lupus erythematosus
	Dermatomyositis
	Sjögren Syndrome
	Behçet disease
	Non-specific connective disease
	Inflammatory bowel disease
Infections	Upper respiratory tract infections: Streptococcal pneumonia is the most commonly described infection. Typhus, toxoplasmosis, Tonsillitis, hepatitis, vulvovaginitis, Salmonella, Staphylococcus species, Yersinia enterocolitica, Entamoeba coli, Helicobacter pylori, Borrelia burgdorferi, Tuberculous mycobacteria, Mycobacterium chelonae, coccidiomycosis, HIV, cytomegalovirus, hepatitis
	A, hepatitis B.
Drug-related	Trimethoprim-sulfamethoxazole, trans retinoic acid, minocycline, G-CSF, lithium, furosemide, hydralazine, carbamazepine, oral contraceptives, the Mirena intrauterine device, COX- inhibitors, azathioprine, doxycycline, diazepam, diclofenac, nitrofurantoin, propylthiouracil, lenalidomide, bortezomib, abacavir, imatinib and vaccinations (eg, for bacille Calmette-Guérin, smallpox, streptococcus pneumonia, influenza).
Miscellaneous	Accompanying spinal surgery, or pregnancy sarcoidosis, erythema nodosum, relapsing poly-
	chondritis, or thyroiditis (Grave's disease and Hashimoto's thyroiditis). polycythemia vera, ery-
	thema nodosum.
Idiopathic	Without no apparent underlying condition

treatment and response to corticosteroid therapy.^{7,11} Our patient had two major and four minor criteria. Fever, leukocytosis, and lack of response to antibiotic developed in the beginning and arthralgia was late-onset manifestation, which confirmed the diagnosis of acute neutrophilic dermatosis.

Sweet syndrome may have diverse clinical manifestations including cutaneous and extracutaneous ones; gastrointestinal, pulmonary, cardiovascular, nephrologic, ophthalmologic, musculoskeletal and central nervous system.

Musculoskeletal manifestations are among the frequent signs or symptoms of Sweet's syndrome. Up to 62% of the patients have musculoskeletal manifestations including myalgia, arthralgia, and arthritis. ¹⁴ Nolla and colleagues presented three patients with Sweet syndrome and arthritis and found that arthritis was predominantly asymmetric, not deforming, and usually involved large joints. Joint manifestations might occur before or after the dermatosis. 15 They concluded that Sweet syndrome should be considered in the differential diagnoses of any patient with erythematous skin lesions and arthritis. Also there are other reports regarding joint manifestations of Sweet syndrome in the literature. 16,17 Our patient developed multiple joint arthritis and arthralgia with a slow response to steroids, which ultimately recovered completely.

Acknowledgment

We are grateful to Mahsa Naseri, Associate Professor of Dermatology Shahid Faghihi Hospital, for her guidance in management of the patient.

Conflict of Interest: None declared

References

- Sweet RD. An Acute Febrile Neutrophilic Dermatosis. Br J Dermatol 1964: 76: 349-56.
- Alavian CN. Acute Febrile Neutrophilic Dermatosis. www.e-medicine.com/Der M/topic 11. 2007.
- Fett DL, Gibson LE, Su WP. Sweet's syndrome: systemic signs and symptoms and associated disorders. Mayo Clin Proc 1995; 70: 234-40.
- Barnhill RL, Busam KJ, Vascular diseases in histopathology of the skin, Elder D, ed., N.Y., 1997. p. 204-6.

- Reuss-Borst MA, Pawelec G, Saal JG, et al. Sweet's syndrome associated with myelodysplasia: possible role of cytokines in the pathogenesis of the disease. Br J Haematol 1993; 84: 356-8.
- Jeanfils S, Joly P, Young P, et al. Indomethacin treatment of eighteen patients with Sweet's syndrome. J Am Acad Dermatol 1997; 36: 436-9.
- Von den Driesch P. Sweet's syndrome (acute febrile neutrophilic dermatosis). J Am Acad Dermatol 1994: 31: 535-56.
- Cohen PR. Sweet's syndrome--a comprehensive review of an acute febrile neutrophilic dermatosis. Orphanet J Rare Dis 2007; 2: 34.
- Hazen PG, Kark EC, Davis BR, et al. Acute febrile neutrophilic dermatosis in children. Report of two cases in male infants. Arch Dermatol 1983; 119: 998-1002.
- 10 Cohen PR, Kurzrock R. Sweet's syndrome: neutrophilic dermatosis classically associated with acute onset and fever. Clin Dermatol 2000: 18: 265-82.
- 11 Dunn TR, Saperstein HW, Biederman A, Kaplan RP. Sweet syndrome in a neonate with aseptic meningitis. Pediatr Dermatol 1992; 9: 288-92.
- 12 Lear JT, Atherton MT, Byrne JP. Neutrophilic dermatoses: pyoderma gangrenosum and Sweet's syndrome. Postgrad Med J 1997; 73: 65-8.
- 13 Azeka TN, Pereira PC, Santamaria JR. Sindrome de Sweet a propósito de 10 casos / Sweets syndrome 10 case study. An bras dermatol 1999; 74: 233-8.
- 14 Honigsmann H, Cohen PR, Wolf K, et al. Sweet's syndrome. In: freedberg IM, Eisen Az, Wolff K et al, eds. Fitzpatrick's dermatology in general medicine. NewYork: Mc Graw-Hill, 1999. p. 1117-23.
- 15 Nolla JM, Juanola X, Valverde J, et al. Arthritis in acute febrile neutrophilic dermatosis (Sweet's syndrome). Ann Rheum Dis 1990: 49: 135.
- 16 Gunawardena DA, Gunawardena KA, Ratnayaka RM, Vasanthanathan NS. The clinical spectrum of Sweet's syndrome (acute febrile neutrophilic dermatosis)-a report of eighteen cases. Br J Dermatol 1975; 92: 363-73.
- 17 Brown AM, Davies MG, Hickling P. Recurrent tenosynovitis in Sweet's syndrome. Rheumatology (Oxford) 2002; 41: 1067-9.